

SENSORINEURAL HEARING LOSS IN MECONIUM ASPIRATION SYNDROME: A CASE STUDY

Mita Sarkar¹, **Pamela Samaddar Sardar²*

¹ Lecturer, Speech and Hearing, AYJNIHH, ERC, Kolkata ^{2.*}Audiologist and Speech-Language Pathologist, AYJNIHH, ERC, Kolkata

ABSTRACT

Meconium aspiration syndrome (MAS) is a condition that occurs when a newborn infant aspirates or breathes in a mixture of meconium and amniotic fluid. The pathophysiology of MAS is multi-factorial and includes acute airway obstruction, surfactant dysfunction or inactivation, chemical pneumonitis with release of vasoconstrictive and inflammatory mediators, and persistent pulmonary hypertension of newborn (PPHN). All of these conditions might lead to hearing loss as lack of oxygen to the developing brain cells leads to developmental abnormalities and hearing loss and subsequently delayed speech and language development. This disorder often leads to complications like respiratory failure, pulmonary air leaks, and PPHN. There are a number of treatment options of which inhaled nitric oxide (INO) has led to the decreased mortality and the need for extracorporeal membrane oxygenation (ECMO) use.

We present a case aged 3yrs with a complaint of speech and hearing problem. The child has a history of meconium aspiration. The child was kept in NICU for 24hours. A full audiological and speech evaluation was conducted. The child is continuing speech therapy. Through this case study we have attempted to document a case of meconium ingestion and loss of hearing leading to delayed speech and language development and to reassure the fact that proper audiological assessment and its rehabilitation along with speech language therapy can facilitate the patients to fight against the obstacle brought from the meconium ingestion and leading a more or less normal life.

Key Words: Meconium aspiration Syndrome, Audiological manifestation, Speech-Language manifestation, Audiological and Speech-Language Rehabilitation.

INTRODUCTION

Aspiration of meconium occurs when a newborn infant aspirates a mixture of meconium and amniotic fluid (the fluid in which the baby floats inside the mother) before birth or during the birth process. Meconium is a newborn infant's first excrement, which is sticky, thick and dark green and is typically passed, the first few days after birth. The aspirated meconium can partially or completely block the baby's airways, making it difficult for the infant to breathe and causing irritation or a lung infection. The meconium aspiration in effect will result into mild, moderate to severe difficulties in breathing. Causes are varied like smoking during pregnancy, gestational diabetes, high blood pressure or other medical conditions, poor growth of foetus, prolonged or difficult delivery and complications with the umbilical cord or placenta.

ISSN (Online) : 2347-4793

The study endeavors to focus on the disease course, management and relationship between hearing loss of the child and Meconium ingestion causing speech and language delay. Severely affected babies may develop chronic lung disease, developmental abnormalities and hearing loss (https://www.luriechildrens.org). About 2–9% of infants born through meconium stained amniotic fluid (MSAF) develop MAS (Cleary and Wiswell, 1998; Dargaville and Copnell, 2006; Velaphi and Vidyasagar, 2006). MAS occurred in 1,061 of 2,490,862 live births, reflecting an incidence of 0.43 of 1,000. In the United States, the incidence of MAS decreased nearly fourfold from 5.8% to 1.5% between 1990-1992 and 1997-1998 and this was attributed to a 33% reduction in births at more than 41 weeks gestation (Yoder, Kirsch, Barth Jr., and Gordon, 2002). MAS requiring intubation occurs at higher rates in pregnancies beyond 40 weeks. 34% of all MAS cases born after 40 weeks required intubation compared to 16% prior to 40 weeks (Dargaville, 2006). Treatment includes mainstay therapy with O₂ supplement, intubation and mechanical ventilation, Extracorporeal membrane oxygenation (ECMO), suction of meconium from below the vocal cords, inhaled nitric oxide (INO) in cases of pulmonary hypertension (Dargaville, 2012), and hyperventilation induced alkalosis.

CASE STUDY

A male child, came to the institute at the age of 1year 10 months with a complaint of speech and Hearing problem. He mainly uses gestures with vocalization to express his needs. Problem was noticed at 3months of age. There is no significant prenatal history. In peri-natal history the discharge certificate informs to have meconium ingestion for which the child was in neonatal care unit (NICU) for 24 hours right after birth, the child had a forceps delivery and a full term baby with normal birth cry. Birth weight of the child was 2.5 kg. Post natal history reveals pneumonia at the age of 11 months. Earlier treatment taken from a medical institute and was audiologically diagnosed as severe to profound sensorineural hearing loss and was recommended and fitted behind the ear (BTE) hearing aid binaurally. The developmental history was reported to be age appropriate motor development. Social developmental history was also age appropriate as reported.

A thorough Audiological and Speech language evaluation was administered at our institution comprised of behavioral observation audiometry, immitance audiometry and Auditory Brainstem Response Audiometry (ABR) techniques initially. The child has been given a Behavioral observation audiometry test which ended with the diagnosis of severe to profound hearing loss whereas in Impedance audiometry it revealed bilateral 'A' type tympanogram with absence of acoustic reflexes bilaterally. ABR test (Fig.1) confirmed the hearing loss which reports, peak V not obtained even at 95 dBnHL in both the ears indicating severe to profound hearing loss bilaterally. After undergoing the batteries of tests audiologically the case was diagnosed to have bilateral severe to profound sensorineural hearing loss. In audiological management, he was recommended and fitted behind the ear hearing aid binaurally which he was recommended and fitted before coming to this institute. In Speech and Language Assessment the Receptive expressive emergent language scale (REELS, Bzoch and League, 1971; Bzoch, League and Brown, 2003) was administered which revealed a Receptive and Expressive Language age of 11-12 months. Scales for early communication skills (SECS) (Ann. V Geers, 1975) and Gestural Scale (Savithri, S.R 1988) were administered where the combined receptive language age (CRLA) and combined expressive language age (CELA) are less than 2 years and the Gestural Scale opened up in reception and expression of 16 to 18 months. The Communication-DEALL checklist (Karanth, 2007) evaluates the current levels of Gross Motor skills (GM), Fine Motor skills (FM), Activities of Daily Living (ADL), Receptive Language (RL), Expressive Language (EL), Cognitive Skills (CS), Social Skills (SS) and Emotional Skills (ES). The Communication-DEALL checklist, gives the levels pre-therapeutically as - GM, FM, ADL, CS, SS and ES are all in the age range of 32 months whereas RL was 12 months while EL was 14 months. The cognitive developmental milestones (L.Nicolosis, et.al., 1989) was at the level of early childhood (12-24 months). In cognitive development Piagetian stage was Tertiary circular reaction. Social development milestones (L.Nicolosis, et al., 1989) was at the level of early childhood, the age range is 12-24 months. Fine and gross motor developmental milestones (L.Nicolosis, et al., 1989) was at the level of early childhood, 12-24 months. The level of expression (Goetz, et al., 1989), vocally it was formal symbolic communication and in motor gestural it was concrete symbolic communication. Psychological assessment reveals age appropriate developmental function and socially adaptive. Child was availing the early childhood educational program (ECE) at the institute. The case is undergoing speech therapy at the institute. A therapy plan was made. The goals included, Auditory Training, improving receptive and expressive speech and language developmental levels. The pre and post-therapeutical levels of speech-Language and other developments is depicted in table 1.

17

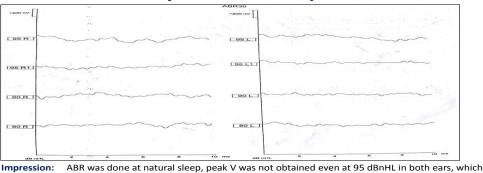

Auditory Brainstem Response

reveals that threshold might be beyond that, which is suggestive of severe to profound hearing loss in both ears. Diagnosis: Bilateral severe to profound hearing loss

FIG. 1: Auditory brainstem response for the right and left ear of the case

The child is undergoing speech-language therapeutic session at the therapeutic department of the institute once in a week with early childhood education program (ECE) in the education department since last 1 year and more. At present he is 3 years of age.

Post therapeutically after one year two months, in Speech and Language Assessment the Receptive expressive emergent language scale was administered which revealed a Receptive and Expressive Language age of 20-22 months. SECS and Gestural Scale were administered where the CRLA is 3 to 3.11 and CELA is 2 to 2.11 years and the Gestural Scale enhanced to reception and expression of 18 to 20 months. The Communication-DEALL checklist, gives the levels post-therapeutically as - GM, FM, ADL CS, SS and ES are all in the age range of 42 months whereas RL improved to 28 months while EL became 30 months. The cognitive developmental milestones (L.Nicolosis, et al., 1989) is at the level of preschool (2-4years). Piagetian stage is at preoperational and preconceptual. Social development milestones (L.Nicolosis, et al., 1989) is at the level of preschool, the age range is within 2-5years. The fine and gross motor developmental milestones (L.Nicolosis, et al., 1989) is at the level of preschool, 2-4years range.

Categorical level/scale	Pretherapy- at 1year 10 months of age	Post therapy- at 3 years of age	
REELS (RLA & ELA)	11-12 months	20-22 months	
Gestural Scale	16 to 18 months	18 to 20 months	
SECS	<2 years (CRLA & CELA)	3 to 3.11(CRLA), 2 to 2.11(CELA)	
Communication	32months (GM, FM, ADL, CS, SS, ES)	42months(GM, FM, ADL, CS, SS, ES)	
DEALL	12months (RL), 14months (EL)	28months (RL), 30months (EL)	
Cognitive	12-24 months (category-Early childhood)	2 - 4 years (Category-Preschool)	
developmental			
milestones (Piagetian	(Tertiary circular reaction)		
stage)		(Preoperational, Preconceptual)	
Social development	12-24 months (Early childhood)	2 to 5 years (Preschool)	
Fine and gross motor	12-24 months (Early childhood)	2 to 4 years (Preschool)	

Table.1: Pre and	Post therapeutically S	Speech-Language and	l other developmental levels.
		· · · · · · · · · · · · · · · · · · ·	

DISCUSSION

Aspiration of meconium during intrauterine breathing results in MAS. The pathophysiologic mechanism of hypoxemia in MAS include- a) acute airway obstruction, b) surfactant dysfunction and inactivation, c) chemical pneumonitis with release of vasoconstrictive and inflammatory mediators and d) PPHN (Swarnam, Sovaisham, Sivananda 2012). PPHN often results in the need for mechanical ventilation due to severe respiratory distress. Oxygen deprivation may be responsible for increased risk of acquiring hearing loss (Mann, Cutler and Campbell 2001) and delay in acquisition of speech and language in the long run. ECMO is one of the treatment methods for MAS. Infants with MAS make up approximately 35% of the infant population who require ECMO (Short,

ISSN (Print) : 2320-5504

ISSN (Online) : 2347-4793

1995). Survivors of extracorporeal membranous oxygenation (ECMO) treatment are at risk for serious neuro-developmental disorders or neurologic sequelae. Study conducted on 123 ECMO survivors born between 1987 and 1996, at least 30 survivors have confirmed sensorineural hearing loss, and progressive hearing loss has been confirmed in 10 subjects (Mann and Adams, 1998). The risk factors that appear relevant to late-onset progressive hearing loss are persistent pulmonary hypertension of the newborn (PPHN), family history of hearing loss, prematurity, and mechanical ventilation (Mann, Cuttler and Campbell 2001). PPHN and Mechanical ventilation co-exist in cases with MAS, which contributes to hearing loss. The case originated during the perinatal period where following the delivery the child was in NICU and under mechanical ventilation for 24hours which have contributed to the onset of hearing loss. The child came to us at age of 1 year 10 months after which a thorough audiological and speech language assessment was conducted which revealed a severe to profound sensorineural hearing loss resulting to speech and language delay. The child had undergone speech therapy for about 1 year two months. The hearing loss resulted in speech and language delay. The comparison of pre and post therapeutic levels in all the aspects reveals improvement of the child (table 1). Post-therapeutic levels reveals that he has reached the level of 2 years and above with one year two months of rigorous speech therapy from the level of 1 year pretherapeutically. In REELS the RLA and ELA have reached the level of 20 to 22 months from the level of 11-12 months, REELS scale has been administered as the case was wearing hearing aid and had taken some speech therapy sessions before coming to the institute. In gestural scale we achieved a much opted result that is there is not much improvement as the child has started using the audio-verbal mode of communication more frequently. In SECS the child has surmounted another 1 year of delay from the initial level in expression, and approximately 2 years in reception. A valuable improvement has been noticed in receptive and expressive level of communication DEALL. In reception and expression, the pre-therapeutic level was at 12 months and 14 months, where the level has reached 28 months and 30 months respectively post-therapeutically. The other aspect of development like social, cognition and motor development is age appropriate pre and post-therapeutically as expected in a pure hearing loss case. The outcome of the study indicates that early detection and proper audiological, speech and language management may bring improvement in the cases of sensorineural hearing loss where the cause is meconium ingestion. It is also evident from the study and literature review that when the ingestion of meconium brings lung disease and developmental abnormalities, it complicates the situation further, which the case is spared off.

CONCLUSION

This is a rare syndrome with heterogeneous group of changes in various organs. It requires teamwork in order to provide early diagnosis and treatment of numerous malformations. Hearing loss is one of the anomalies associated with this syndrome which can be diagnosed at the earliest. Although the loss might not occur at infancy but as the child grows it may gradually develop. A proper test battery approach in relation to audiological tests, speech language assessments and appropriate guidance and counseling can bring optimal rehabilitation if the child is identified at an early age. Rehabilitation requires an ongoing regular checking and monitoring on all the domains of the disorder. The prognosis of these cases is satisfactory as they can lead a less hazardous, normal life if they get proper assessment and treatment through life.

REFERENCES

- 1. Amiel-Tison C, Grenier A. Neurological Assessment During First Year of Life. Oxford Press: New York, 1979.
- 2. Andrews AF, Nixon CA, Cilley RE, Roloff DW, Bentlett DH. One to three year outcomes for 14 neonatal survivors of ECMO. Pediatrics 1986; 78(4): 692–698.
- 3. Bartlett RH, Roloff DW, Connell RG, Andrews AT, Dillon PW, Zwischenberger JB.Extracorporeal circulation in neonatal respiratory failure: a prospective randomized study. Pediatrics 1985; 76: 479–487.
- 2.Berkus MD, Langen O, Samueloff A, Xenakis EM, Field NT, Ridgway LE. Meconium stained amniotic fluid: increased risk for adverse neonatal outcome. Obstet Gynecol 1994; 84: 115.
- 3. Bozch K and League R 1971. Receptive Expressive Emergent Language Scale. Baltimore : MD: University Park Press.
- 4. Bozch K ,League R and Brown 2003.Receptive Expressive Emergent Language Scale-3.
- 5.Brett C, Dekle M, Leonard CM, Clark C, Snederman S, Roth R et al. Developmental follow-up of hyperventilated neonates: preliminary observations. Pediatrics 1981; 68(4): 588–591.
- 6. Bloom RS, Cropley C. Textbook of Neonatal Resuscitation, 4th edn, Elk. Grove Village, IL: American Heart Association, American Academy of Pediatrics, 2000
- 7.Cheung PY, Robertson CM. (1994) . Neurosensory hearing loss in neonates with severe hypoxemia. Acta Otolaryngol Suppl (Stockh) 514:81-84 .218
- 8.Dargaville PA, South M, and McDougall PN, "Surfactant and surfactant inhibitors in meconium aspir.ation syndrome," *The Journal of Pediatrics*, vol. 138, no. 1, pp. 113–115, 2001.

ISSN (Online) : 2347-4793

9.Dargaville, P. A.; Copnell, B.; Australian and New Zealand Neonatal Network (2006). "The Epidemiology of Meconium Aspiration Syndrome: Incidence, Risk Factors, Therapies, and Outcome". Pediatrics **117** (5): 1712–21.

10.Dargaville PA, Mills JF, Copnell B, Loughnan PM, McDougall PN, and Morley CJ, "Therapeutic lung lavage in meconium aspiration syndrome: a preliminary report," *Journal*

of Paediatrics and Child Health, vol. 43, no. 7-8, pp. 539–545, 2007.

11. Dargaville PA, Copnell B, Mills J F et al., "Randomized controlled trial of lung lavage with dilute surfactant for meconium aspiration syndrome," *Journal of Pediatrics*, vol.158, no. 3, pp. 383–389, 2011.

12.Dargaville PA, "Respiratory Support in Muconium Aspiratory Syndrome: A Practical guide," *International Journal of Paediatrics*, Volume 2012, Article ID 965159, 2012.

13. Ellington M, O'Reilly D, Allred EN, McCormick MC, Wessel DL, Kourembanas S. Child health status, neurodevelopmental outcome, and parental satisfaction in a randomized, controlled trial of nitric oxide for persistent pulmonary hypertension of the newborn. Am Acad Pediatr 2001; 107(6): 1351–1356.

14.Goetz L,Guess D,and Campbell K.S.,Innovative Programs design for indivisuals with dual sensory impairments(1989),Brooks Publishing Co.,Baltimore,Maryland.

15. Mann T, Cutter K, Campbell C.Newborn Hearing Screens May Give a False Sense of Security(2001). J Am Acad Audiol 12 : 215-219.

16.Hendricks-Munoz K, Walton J. (1988) . Hearing loss in infants with persistent fetal circulation. Pediatrics 81:650-656 . Joint Committee on Infant Hearing. (1990) . Position statement. ASHA 33(Suppl 5) :3-6 .

17.Newborn Hearing Screens/Mann et al Fujikawa S, Yang L, Waffarn F, Lerner M. (1997).

Persistent pulmonary hypertension of the newborn(PPHN) treated with inhaled nitric oxide: preliminary hearing outcomes . J Am Acad Audiol 8:263-268.

18. Joint Committee on Infant Hearing. (1994) . Position statement. Audiology Today 6:6-9 .

19.Joint Committee on Infant Hearing. (2000) . Year 2000 position statement: principles and guidelines for early detection and intervention programs . Am JAudiol 9:9-29.

20.Kaga M, Inagaki M, Kawano T. (1995) . Deterioration of ABR and prgressive hearing impairment after discharge from neonatal intensive care unit (NICU) . Electroencephalogr

Clin Neurophysiol 97 :S191.

21.Kaga M, Inagaki M, Kawano T. (1997, June). Progressiue Hearing Loss in Patients with Neonatal Persistent Pulmonary Hypertension . Presented at the IERASGConvention, Memphis, 22.TN. Kawashiro N, Tsuchihashi N, Koga K, Ito Y, Kawano H.(1994) . Idiopathic deafness or hearing loss of unknown etiology following discharge from the NICU. Acta Otolaryngol Suppl (Stockh) 541:81-84.

23.Kawashiro N, Tsuchihashi N, Koga K. Kawano T, Itoh.Y (1996) . Delayed post neonatal intensive care unit hearing disturbance. Int J Pediatr Otorhinolaryngol 34(1-2):35-43.

24.Konkle DF, Knightly CA. (1993) . Delayed onset hearing loss in respiratory distress syndrome : case reports. Jam Acad Audiol 4:351-354 .

25.Lasky RE, Wiorek L, Becker TR. (1998) . Hearing loss in survivors of neonatal extracorporeal oxygenation and high frequency oscillatory therapy. J Am Acad Audiol 9:47-58 .

26.LeavittAM, Watchoko JF, Bennett FC, Folsom RC. (1987) .Neurodevelopmental outcome following persistent pulmonary hypertension of the neonate. J Perinatol 7:288-291 .

27.Savithri,S.R(1988).A Gestural Scale for hard of hearing children.JAIISH,19,37-46.

28. Sriram W, Khoshnood B, Singh JK, Msieh HL, Lee KS. Racial disparity in meconiumstained amniotic fluid and MAS in the US, 1989–2000. Obstet Gynecol 2003; 102(6):12 62–1267.

29.Swarnam K, Soraisham A S and Sivanandan S, Advances in the Management of Meconium Aspiration Syndrome" Volume 2012, Article ID 359571, 7 pages.

30. Rossetti L. Infant Toddler Language Scale. East Moline Illinois Linguisystems. RosettiLouis: Illinois, 1990.

31. Wiswell TE, Bent RC. Meconium staining and meconium aspiration syndrome. PedClin North Am 1993; 40: 957.

32.Bascik RD. Meconium aspiration syndrome. Pediatr Clin North Am 1977; 24: 467..

33. Velaphi S and Vidyasagar D, "Intrapartum and post delivery management of infants born to mothers with meconium stained amniotic fluid: evidence-based recommendations," *Clinics in Perinatology*, vol. 33, no. 1, pp. 29–42, 2006.

34. Vidyasagar D, Yeh T, Harris V, Pildes R. Assisted ventilation in infants with meconiumaspiration syndrome. Pediatrics 1975; 56: 208.

35.Walsh-Sukys MC, Bauer RE, Cornell DJ, Friedman HG, Stork EK, Hack M. Severerespiratory failure in neonates: mortality and morbidity rates and neurodevelopmental

outcomes. J Pediatr 1994; 125(1): 104–110.